VASCULAR MAPPING OF TREATED MELANOMA METASTASES

By: Robert L. Bard, MD, PC, DABR, FASLMS



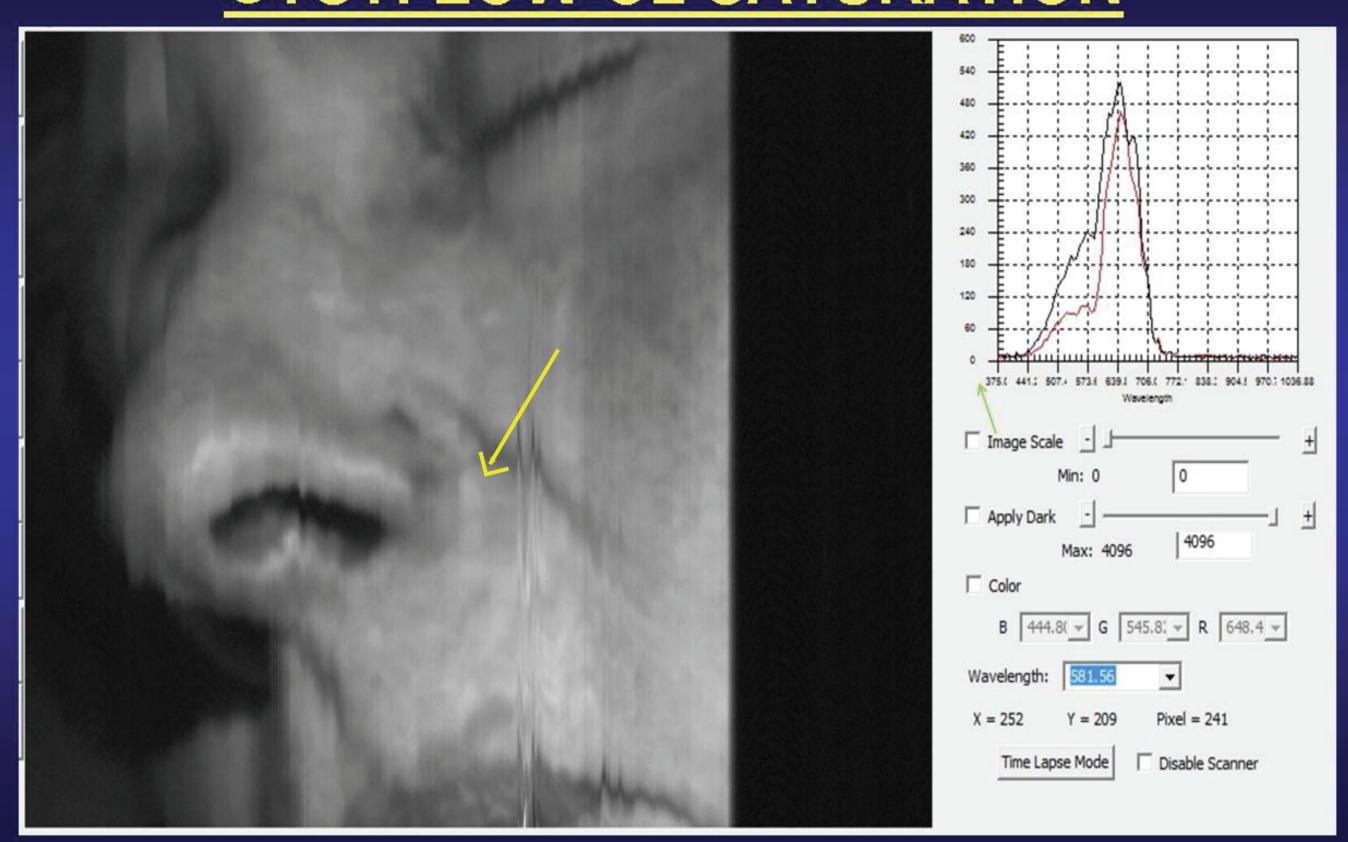

Metastatic melanoma treated with a combination: HDAC inhibitor + radiotherapy

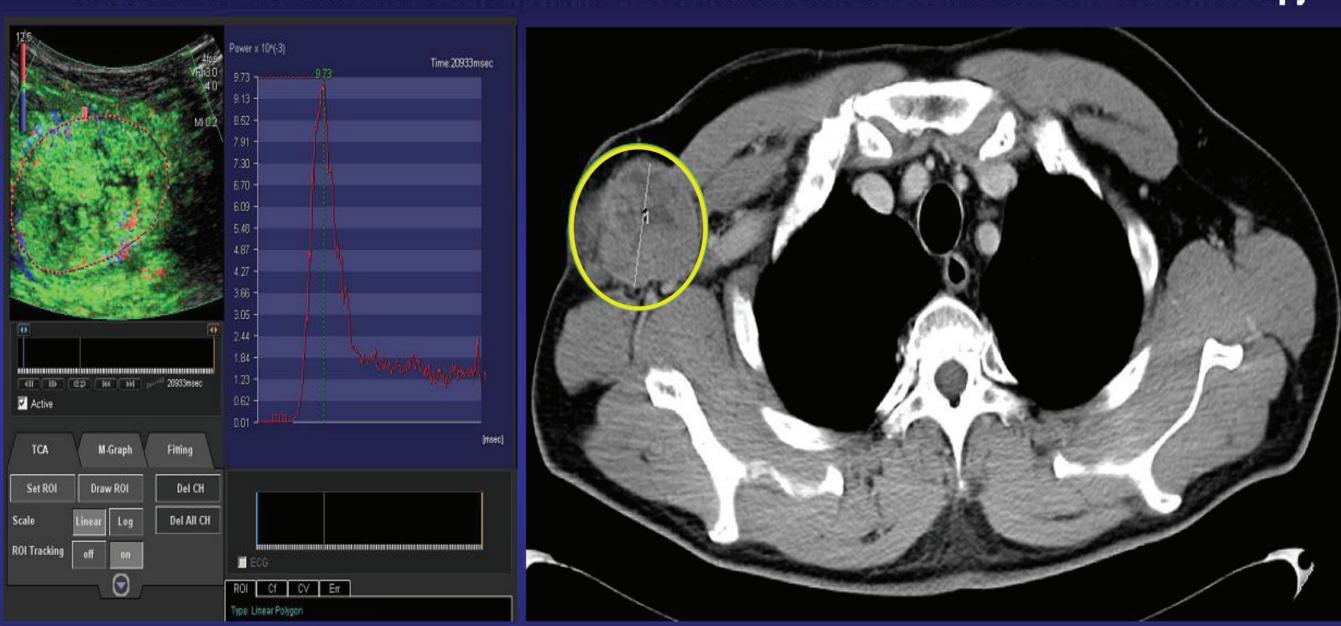

CEUS=CONTRAST ENHANCED

ULTRASOUND and CT-scan at Baseline

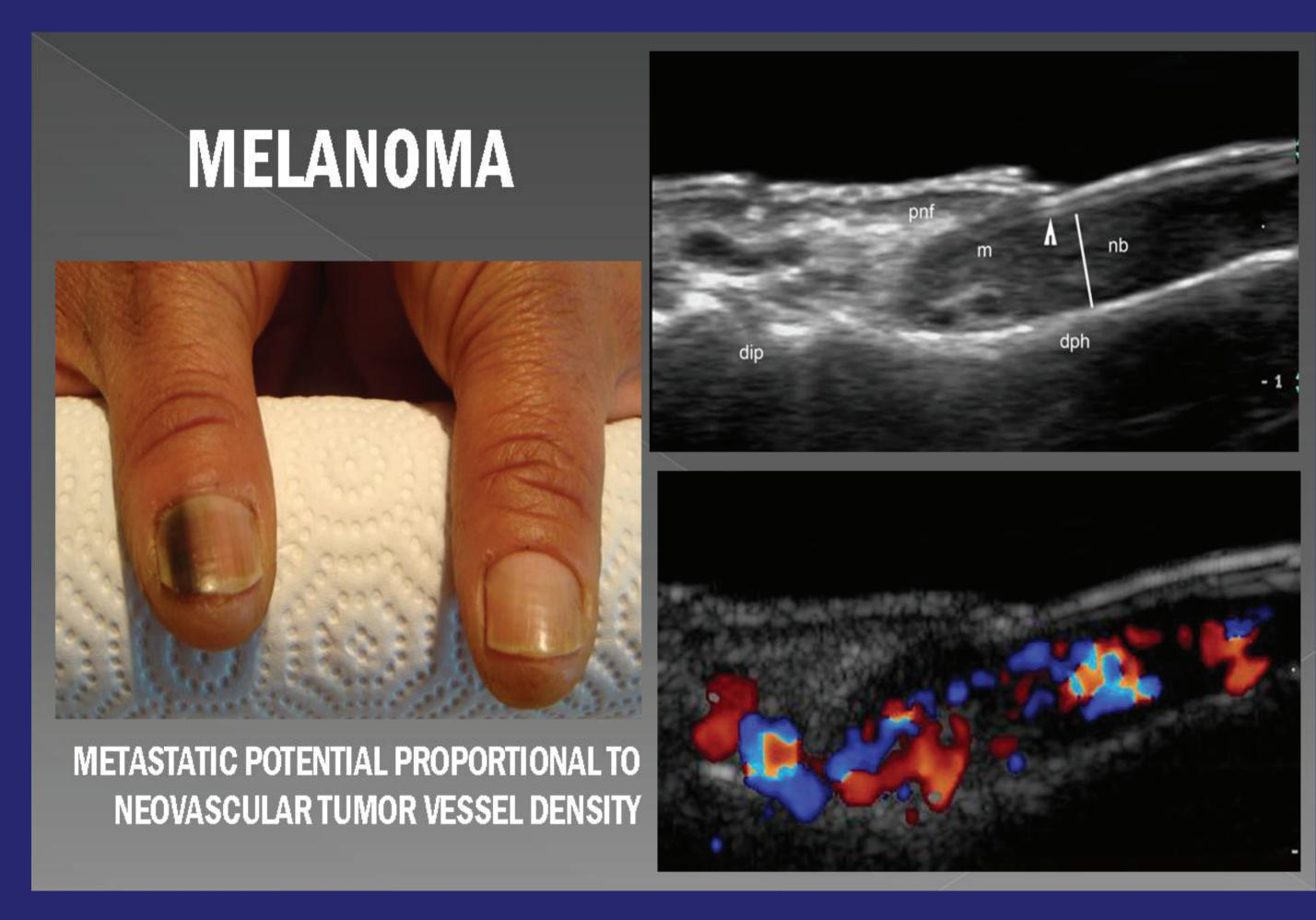

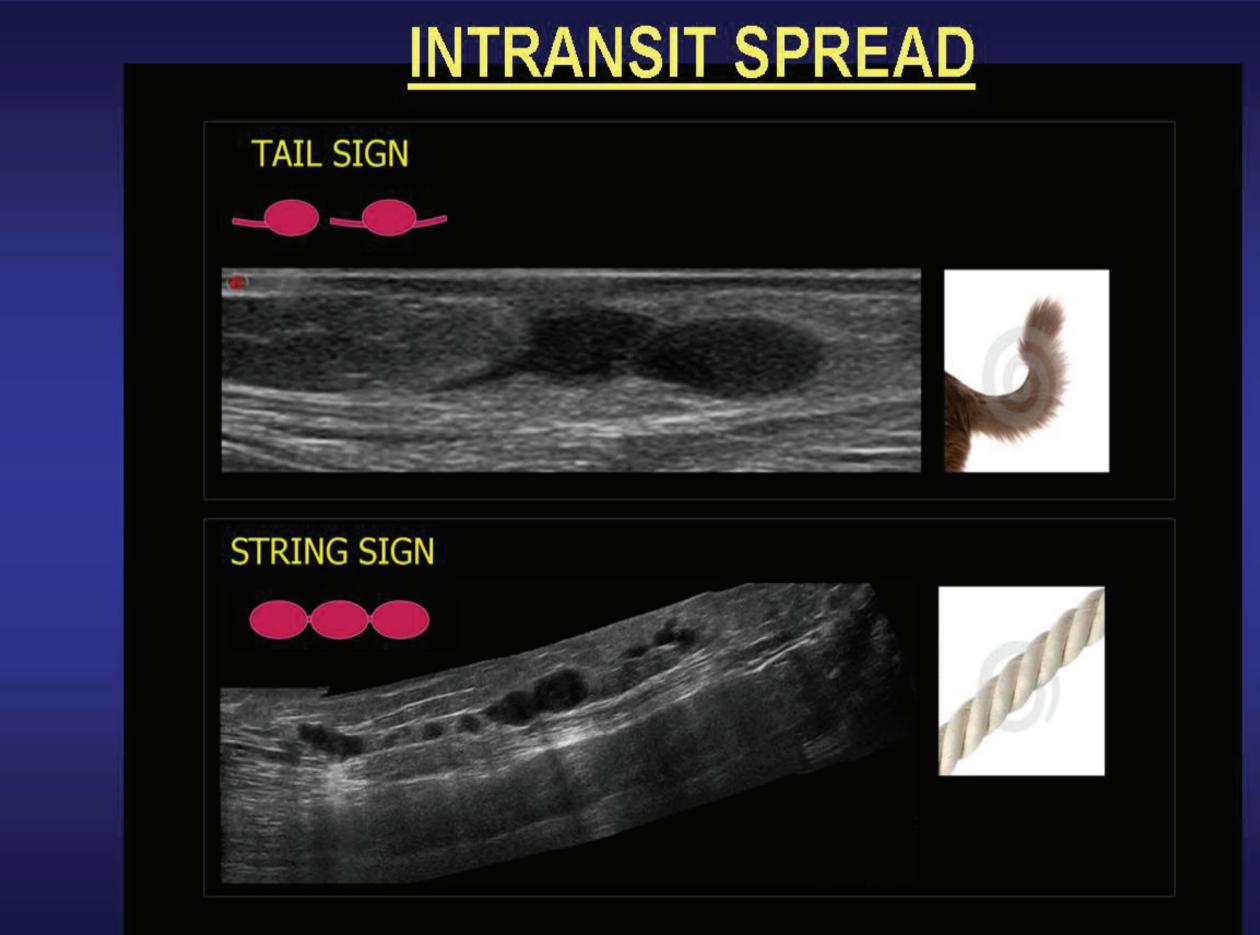

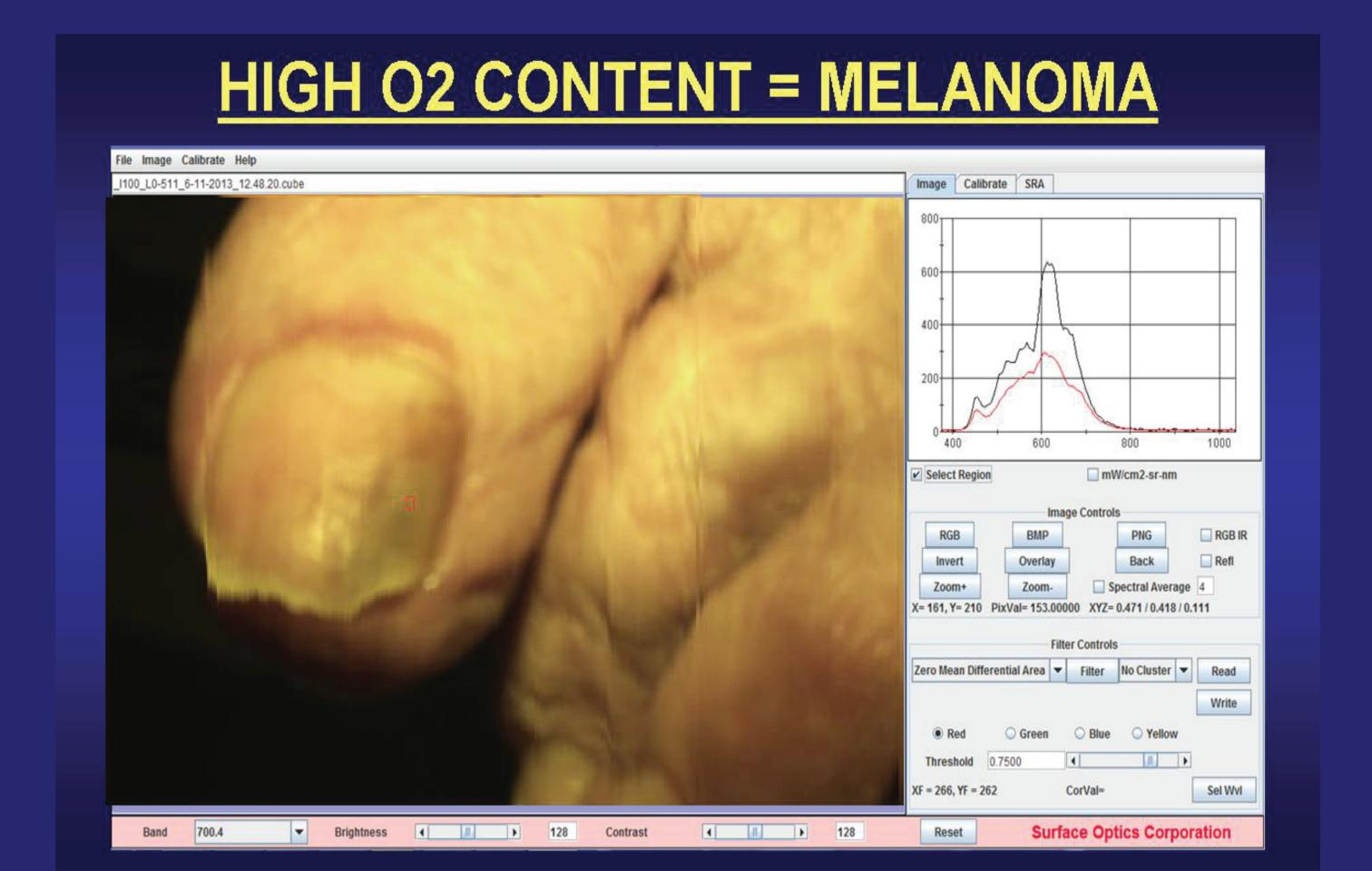

Day 42

COMPLETE TRANSFORMATION INTO A CYST WITH DECREASED VOLUME
(SIX WEEKS)





